#### **CAUSELESS HAPPINESS ORGANISATION-REGISTRATION FORM**

#### SPONSERSHIP FORM FOR FINANCIAL ASSISTANCE FOR MEDICAL TREATMENT

PATIENT REG NO : CHO/585/ DATE : 22/10/24

#### **BENEFICIARY DEMOGRAPHY**

PATIENT'S NAME: ISIKA

AGE: 2 YEAR

**RELIGION: HINDU** 

**GENDER: FEMALE** 



### PATIENT'S FAMILY DETAIL (IN MIN 30 WORDS)

Baby Isika is suffering with Sacrococcygeal teratoma (SCT) the most common tumor found in newborns. It develops before birth and grows from a baby's tailbone. Her treatment is going on AIIMS Hospital. Isika's father is unemployed and hardly earns bread for his family. They are in very miserable situation currently, kindly help child for her chemotherapy and surgery treatment.

### **GUARDIAN 'S DETAIL:**

FATHER'S NAME: Mr. JAI KISHAN

OCCUPATION:NA

SIBLING: NA FAMILY INCOME: NA

### **TREATMENT DETAILS:**

PATIENT SUFFERING FROM: Sacrococcygeal teratoma (SCT)

TREATMENT PRESCRIBED: CHEMOTHERAPY AND SURGERY

APPROXIMATE EXPENSE FOR WHICH FINANCIAL ASSISTANCE REQUIRED: 1,50,000

TREATMENT IS DONE AT: Aiims Hospital, New Delhi

### **DECLARATION:**

I HEREBY DECLARE THAT THE INFORMATION GIVEN ABOVE IS TRUE AND TO THE BEST OF MY KNOWLEDGE.I AM NOT IN THE FINANCIAL POSTION TO ARRANGE FUNDS REQUIRED FOR THE TREATMENT OF MY CHILD.I AM FULLY AWARE OF THE FACT THE ORGANISATION WILL BE RAISING FUND FOR THE TREATMENT OF MY CHILD AND I HAVE NO OBJECTION WITH IT.

#### (SIGN OF THE FATHER/GUARDIAN)



भागान गण्ट मधर्य व्यामतेम हत्यानम अमानाड आय मिन विदेश का नाम के TSIKA है डमिकी 394 2 साला 2 महन है की बिजी का हमर केंसब है िक्सिका) हैताल ियुक्ती है क्या में जल कि SINES of the ore old on soller on the हर रवन्या अराया है जिस जाड़न में में असमा है जे कि के लोग पायर CHECT जाया 29218 के डमोल्ड अंपमे विषेत्र ही लि मेर लिंग में हमारी में हमारी में हमारी में देव all of 2/21/21 28011 Ejoly ald Carriers 17 5719 MINON/ BARUT SOUT HERT



### RADIOLOGY UNIT

Dr. B. R. Ambedkar Institute Rotary Cancer Hospital All India institute of Medical Science, New Delhi, 110029

Patient Name

ISIKA ISIKA

Gender/Age

F/2 y

UHID

106973392

Exam Date

09/07/2024 1:16PM

OPD / Ward:

Paediatric Surgery-IRCH

Modality

CT

Procedure Name

IRCH CT Chest, Abdomen, Pelvis

### **CECT CHEST and ABDOMEN**

Clinical history: Case of tumour in sacrococcygeal region, S/p surgery (November 2023) and chemotherapy. Histology s/o yolk sac tumour. F/U CT.

### Chest:

Bilateral lungs are normal.

Heart and mediastinal vessels are normal.

No significant mediastinal or axillary adenopathy.

No pleural or pericardial effusion.

Tracheobronchial tree is normal.

### Abdomen:

Post operative changes are seen in the form of non visualization of lower sacral vertebrae (S4 and 5) and coccyx. Fat stranding is seen in post op bed. Heterogeneously enhancing mass seen in pre sacral space posterior to the rectum, measuring ~ 26X23X29 mm, showing loss of fat planes with the posterior wall of rectum.

Few subcentimetric inguinal lymph nodes are seen bilaterally.

Liver is normal in size and attenuation. No focal lesion or IHBRD.

Gallbladder is distended and appears normal with normal wall thickness. CBD is not dilated.

Pancreas is normal in size and configuration. MPD is not dilated.

Spleen is normal in size, shape and contrast enhancement. No focal lesion is seen.

Bilateral adrenal glands appear normal.

Bilateral kidneys are normal in size, shape and contrast enhancement. No evidence of calculus / hydronephrosis is seen.

No significant retroperitoneal and mesenteric lymph nodes are seen.

Small and large bowel loops appear normal in caliber. Ileocecal junction is defined. No bowel dilatation seen.

No free fluid is seen in abdomen.

Urinary bladder is distended with normal wall thickness.

Visualized rest bones appear unremarkable.

**Comparison**: In comparison with previous scan dated 20/02/24, there is increase in the size of the presacral soft tissue lesion (>20%) - progressive disease.

**Impression**: In this case of tumour in sacrococcygeal region, S/p surgery, present scan shows: Heterogeneously enhancing mass in pre-sacral space posterior to the rectum, as described - progressive disease

अ० भा० आ० सं० अस्पताल / A.I.I.M.S. HOSPITA बहिरंग रोगी विभाग / Out Patient Department अपनार्क अन्तर धुमपान सना है। / SMOKING IS PROHIBITED IN HOSPITAL PREMISES Addren Surgical O. P. व्यापा वार्थ, इमल-35-%? Third West Room Me A एकक / Unit ब<sub>े</sub>रो<sub>ं</sub>वि॰ पंजीकृत सं॰ / O.P.D. Regn बाल शल्यचिकित्सा UHID:106973392 कमरा / Room पताः 🔏 Address 🛒 🗷 G-31 Quaue / F32 Dept No 20230220005269 Unit-I, Paediatric Surgery ISIKA ISIKA D/O JAY KISHAN 2<sup>V</sup> 1M 28D / =/(महिला) TUE मेराल NAGLA SURAJ POST-HIMMATPUR TUNDLA, FIROZABAD, UTTAR PRADESH, reatment ugct Isca Ph 9634033827 General Rs. 0 Follow Up Patient दिनाक / Date No cough/dysumes. MRC ( 24/ 24/ Hzu). CECT. CAP-94 24. - Recisoreret man presaceral origion abulting the section. - involvement lower most vacual canal AFP-20/6/201-165 rg/me NO CALS. 23/8/24-635.9 ng/ml. chest\_ no modelles. Plan - TIP - I su. Cana CECT (9/1/24)-12CA 4 musacuel space, 26× 23 × 29 mm, heree Ogeresus. use shower in head ouces 720 1 in size as compared to scan deted 20/2/24

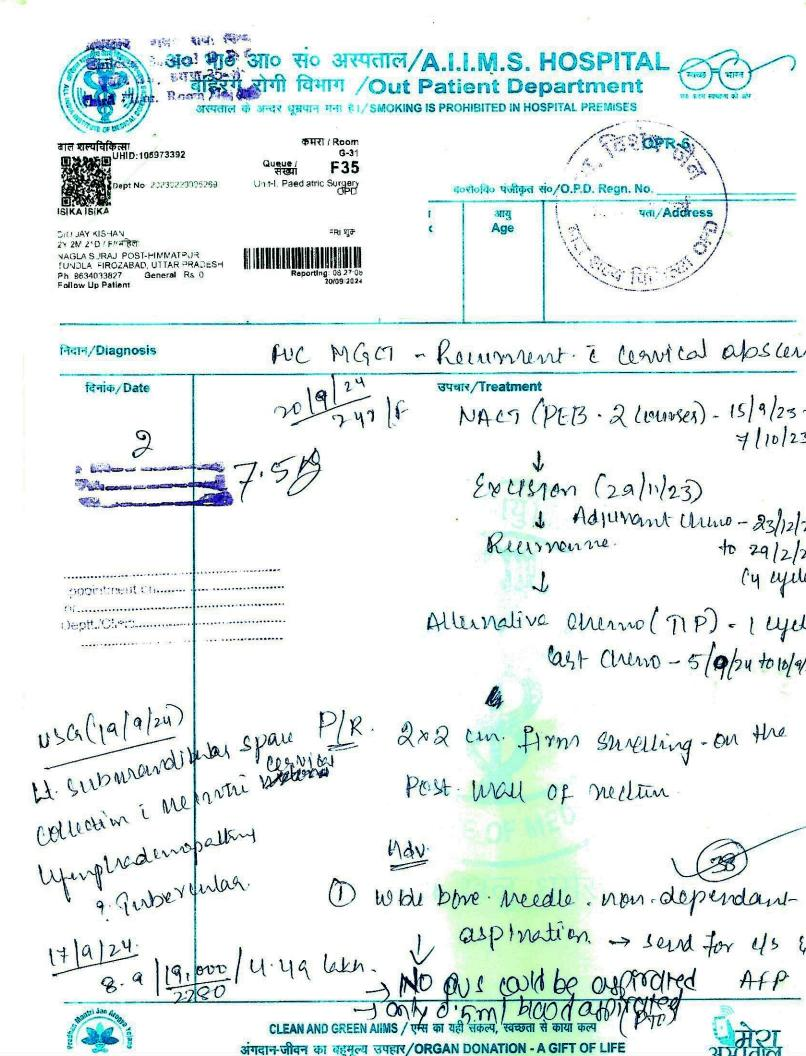



### अखिल भारतीय आयुर्विज्ञान संस्थान;नई दिल्ली ALL INDIA INSTITUTE OF MEDICAL SCIENCES, NEW DELHI

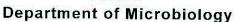



UHID:

106973392

Reg Date:

29/08/2023 10:26 AM

Patient Name:

Miss ISIKA ISIKA

20/00/2020 10.

Sex:

Female

Age:

2 years 2 months 12 days

Department:

DEPT. OF EMERGENCY

Unit Name:

Unit-I

Unit Incharge :

MEDICINE

onic ivalino .

11/09/2024 08:24 PM

Lab Name:

Dr. Rakesh Yadav

Blood Culture (Microbiology Room

No. 2071)

Sample Received

Microbiology

Lab Sub Centre:

17/00/2024 07.F0 DM

Date:

12/09/2024 12:49 PM

Report Generated Date:

Sample Collection Date:

17/09/2024 07:59 PM

Dept / IRCH No:

20240300101435

Recommended By:

Dr. AMBICA SINGH

Lab Reference No:

29877

Sample Details : MBL-110924131 (Blood)

### TEST NAME : BLOOD FOR ANTIMICROBIAL SUSCEPTIBILITY TESTING

1 M 1 M 2 M 1 M 1 M 1 M 1 M 1 M 1 M 1 M	ORGANISM ISOLATE		
Antimicrobial	Enterobacter cloacae	MIC( μg/ ml )	MIC( μg/ ml )
Amikacin	S		
Cefuroxime	S		
Cefipime	S		
Cefaperazone- sulbactum	S		
Cotrimoxazole	S		
Ciprofloxacin	S		
Imipenem	S		
Meropenem	S		
Piperacillin- tazobactum	S		
Colistin	S		
Tigecycline	S		

**Verification Comments:** 

KINDLY CO-RELATE CLINICALLY

Method of Antimicrobial Susceptibility Testing . Vitek 2 system

This is an electronically generated report, authorized signature is not required. The test reports have been authenticated. Partial reproduction of the report is not permitted.

Authorized Signatory

## ALL INDIA INSTITUTE OF MEDICAL SCIENCES (AIIMS)

New Delhi,

### LABORATORY OBSERVATION REPORT

UHID: 106973392

Name: Miss ISIKA ISIKA

Sex: Female

Department: Medical Oncology

Unit In-charge:

Sample Received Time: 11/09/2024 02:20 PM

Reg Date: 29/08/2023 10:26 AM

Ward Name:

Age: 2 years 2 months 12 days

Unit Name: Unit-I

Sample Collection Date: 11/09/2024 09:40 AM

Report Time: 11/09/2024 04:07 PM

### Sample Details :E110924226 (Blood) /

Test Name	Result	Reference Range	Verification Comment
141			
Hemoglobin (Cyanide Free Colorinetric)	9.800 g dL	12 - 15 g/dL	
Hematocrit (Calculated)	32.7756 %	36 - 46 %	
RBC Count	3.820 10\S\6/μL	3.8 - 4.8 10^6/µI.	
WBC Count (Peroxidase Activity	5.140 10\S\6/μL	4 - 10 10^3/μι.	
Platelet Count	714 10\S\3/μL	150 - 400 10^3/μL	
MCV	85.800 fL	83 - 101 fL	
MCH ( Calculated)	25.6545 pg	27 - 32 pg	
MCHC ( Calculated)	29.9003 g dL	31.5 - 34.5 g/dL	
RDW ( Calculated)	18.800 ° o	11.6 - 15 %	
1.42			
Neutrophils (Peroxidase Activity	32.400 %	40 - 80 %	
Lymphocytes	50.500 %	20 - 40 %	
Eosinophils	9.100 %	0 - 7 %	
Monocytes	3.900 %	3 - 11 %	
Basophils	0.700 %	0 - 2 %	
Neutrophils - Abs	1.66536 10\S\3/μL	2 - 7 10^3/μL	
Lymphocytes - Abs	2.5957 10\S\3/μL	1 - 3 10^3/μΙ.	
Eosinophils - Abs	0.46774 10\S\3/μL	0.02 - 0.5 10^3/µД.	
Monocytes - Abs	0.20046 10\S\3/μL	0.2 - 1 10^3/μΙ.	
Basophils-Abs	0.03598 10\S\3/μL	0 - 0.1 10^3/μL	



## अखिल भारतीय आयुर्विज्ञान संस्थान, नई दिल्ली-110029

ALL INDIA INSTITUTE OF MEDICAL SCIENCES, NEW DELHI -110029

आपातकालीन विभाग

UHID No:106973392

(DEPT. OF EMERGENCY MEDICINE)

आपातकालीन नं.(Emergency No): 2024/030/0101435

दिनांक DATE: 17/09/2024

समय TIME: 04:22:20 PM

NON-MLC

नाम NAME: MISS ISIKA ISIKA

अयु AGE : 2 years 2 months 18 days

लिंग/SEX F

D/O: JAY KISHAN पता ADDRESS:

मकान संख्या H.NO:

NAGLA SURAJ, POST-

HIMMATPUR TUNDLA,

FIROZABAD

गली / मुहल्ला STREET/

MOH:

पिन PIN:

दूरभाष सं. PHONE NO:

9634033827

मोबाइल MOBILE NO:

राज्य STATE:

शहर/प्रखंड CITY/BLOCK:

UTTAR PRADESH

9634033827

स्थान Location:

Paediatrics Emergency

Criticality: Red / Yellow / Green

द्वारा BROUGHT BY: Relative

Triage:

Unresponsive

Responsive/

HR

/min

BP

mmHg RR

/min

Iweek

spO<sub>2</sub>

%

Shifted to Paeds/ Main/ New Emergency

Presenting Complaints

Last chame: =

Ifos -9/9.

Primary Assessment (ABCDE): Assessment Pentagon

Airway

Open & stable: Yes/No

If No.....

Breathing: RR 3.2min

Efforts: Normal Poor increased

Auscultation:

Air entry:

Normal/poor/Differential

Added sounds:

None/Stridor/Wheeze/Crackles

SpO2 on Room air...41.

Circulation

HR. Demin

BP.....mmHg

Peripheral pulse: Poor/Good

Central pulse:Poor Good

Skin temp: Warm/cool

Others

Disability

GCS. BLL

Pupil size...../min

Pupillary Reactions.....

Motor activity

Normal & Symmetrical/

Asymetrical/

Posturing/Flacidity/Seizure

Blood Sugar.....mg/dl

Exposure:

Temp.....

Colour: Normal/pallor/cyanosis/

mottled \

Any other skin lesions.....

Diagnosis Y DU

Temp-102.3°f.

exect als



### अखिल भारतीय आयुर्विज्ञान संस्थान,नई दिल्ली ALL INDIA INSTITUTE OF MEDICAL SCIENCES, NEW DELHI NATIONAL CANCER INSTITUTE

UHID:

106973392

Sex:

Female

Patient Name:

Miss ISIKA ISIKA

Sample Received Date:

11/09/2024 02:07 PM

Age:

2 years 2 months 12 days

Department:

Medical Oncology

Unit Name:

Unit-I

Unit Incharge:

Lab Name:

NCI CORE LAB

Lab Sub Centre:

Reg Date:

29/08/2023 10:26 AM

Sample Collection Date:

11/09/2024 09:40 AM

**Report Generated Date:** 

12/09/2024 12:14 am

Dept / IRCH No:

20240300101435

Recommended By:

Dr. S. Gupta

Lab Reference No:

1933

Sample Details: S110924223

Report

Test Name	Result	Comment Normal Range		
AFP (CLIA)	2212.40 ng/ml	• 0 - 8 ng/ml		
<u>LFT</u>		30 au		
TOTAL BILIRUBIN ( Vanadate Oxidation)	0.300 mg/dL	• 0.3 - 1.2 mg/dL		
DIRECT BILIRUBIN ( Vanadate Oxidation)	0.120 mg/dL	• < 0.3 mg/dL		
INDIRECT BILIRUBIN ( Calculated)	0.18 mg/dL	• < 0.9 mg/dL		
SGPT/ALT (IFCC)	17 U/L	• 10 - 49 U/L		
SGOT/AST (Modified IFCC)	37 U/L	• < 34 U/L		
TOTAL PROTEIN (Biuret)	7.700 <b>g/dL</b>	• 5.7 - 8.2 g/dL		
ALKALINE PHOSPHATASE	327 I.U.	• 46 - 116 U/L		
GLOBULIN ( Calculated)	3.5	• 2.5 - 3.4 g/dL		
A/G Ratio ( Calculated)	1.2 ratio	• 1.2 - 2.2 ratio		
Albumin ( BCG Dye Binding)	4.200 <b>g/dL</b>	• 3.2 - 4.8 g/dL		
Gamma-Glutamyl Transferase	63	• < 38 U/L		
RFT				
UREA (Urease with GLDH)	23.500 mg/dL	• < 50 mg/dL		
CREATININE	0.280 mg/dL	• 0.5 - 1.1 mg/dL		
CALCIUM	8.900 mg/dL	• 8.7 - 10.4 mg/dL		
PHOSPHOROUS (Phosphomlybdate/UV)	3.800 mg/dL	• 2.4 - 5.1 mg/dL		
SODIUM (NA ) ( ISE)	136 mmol/L	• 132 - 146 mmol/L		
POTASSIUM (K ) ( ISE)	4.800 mmol/L	• 3.5 - 5.5 mmol/L		
CHLORIDE(CL-) ( ISE)	104 mmol/L	• 99 - 109 mmol/L		
Uric Acid ( Uricase/Paroxidase)	2.600 mg/dL	• 3.1 - 7.8 mg/dL		

Over All Comment:



### RADIOLOGY UNIT

Dr. B. R. Ambedkar Institute Rotary Cancer Hospital All India Institute of Medical Science, New Delhi -110029

Patient Name

ISIKA ISIKA

Gender/Age

F/2y

UHID

106973392

Exam Date

09/07/2024 1:16PM

OPD / Ward:

Paediatric Surgery-IRCH

Modality

CT

Procedure Name

IRCH CT Chest, Abdomen, Pelvis

### **CECT CHEST and ABDOMEN**

Clinical history: Case of tumour in sacrococcygeal region, S/p surgery (November 2023) and chemotherapy. Histology s/o yolk sac tumour. F/U CT.

### Chest:

Bilateral lungs are normal.

Heart and mediastinal vessels are normal.

No significant mediastinal or axillary adenopathy.

No pleural or pericardial effusion.

Tracheobronchial tree is normal.

### Abdomen:

Post operative changes are seen in the form of non visualization of lower sacral vertebrae (S4 and 5) and coccyx. Fat stranding is seen in post op bed. Heterogeneously enhancing mass seen in pre sacral space posterior to the rectum, measuring ~ 26X23X29 mm, showing loss of fat planes with the posterior wall of rectum.

Few subcentimetric inguinal lymph nodes are seen bilaterally.

Liver is normal in size and attenuation. No focal lesion or IHBRD.

Gallbladder is distended and appears normal with normal wall thickness. CBD is not dilated.

Pancreas is normal in size and configuration. MPD is not dilated.

Spleen is normal in size, shape and contrast enhancement. No focal lesion is seen.

Bilateral adrenal glands appear normal.

Bilateral kidneys are normal in size, shape and contrast enhancement. No evidence of calculus / hydronephrosis is seen.

No significant retroperitoneal and mesenteric lymph nodes are seen.

Small and large bowel loops appear normal in caliber. Ileocecal junction is defined. No bowel dilatation seen.

No free fluid is seen in abdomen.

Urinary bladder is distended with normal wall thickness.

Visualized rest bones appear unremarkable.

**Comparison**: In comparison with previous scan dated 20/02/24, there is increase in the size of the presacral soft tissue lesion (>20%) - progressive disease.

**Impression**: In this case of tumour in sacrococcygeal region, S/p surgery, present scan shows: Heterogeneously enhancing mass in pre-sacral space posterior to the rectum, as described - progressive disease



## डा. बी. आर. अम्बेडकर संस्थान रोटरी कैंसर अस्पताल Dr. B.R. Ambedkar Institute Rotary Cancer Hospital अ.भा.आ.सं. अस्पताल/A.I.I.M.S. HOSPITAL

OPR-6

अज्ञात

बहिरंग रोगी विभाग/Out Patient Department

SS/Unit	DR. B.R.A. IRCH,AIIMS,N	OLW DELHI	
== Dept.	IRCH No. 304250	Reg.Date-12/09/2024	Regn. No
नाम / Name	Clinic Paediatric Medical Oncology Clinic Deptt. MEDICAL ONCOLOGY General	Clinic No. 2024//7795 UHID-106973392	जन्म तिथि / Date of Birth
	Name ISIKA D/O- JAY KISHAN Phone No. 9634033827	Sex/Age F/2Y Room 6 (Shift Afternoon)	5210924035 106973392
=== Diagnosis	Address NAGLA SURAJ, POST-HIMMAI PUR UTTAR PRADESH, Pin:0, INDIA	R TUNDLA, FIROZABAD,	ISIKAISIKA
दिनक / Date	ਚ	प्रयार/Treatment	
13/0/24	yolw or sandrep A	garuala su	
	likery Inflammatory	? pyogenii	
: 2kg	0 0	?? tubercular	
	Plan-adised to	um up 🖚 m	20/9/24) ble aspiration
		on friday (	20 (9) 24)
4	f	r wide bone nee	ale aspose
			(A) # 3 MD
_	- syp. Linesolie	d (100mg/sml)	3.5ml 705.
7	- Sub. PCM (3	250 mg   5me) 2	·sml 808· (0/21/2)
73		te de	
	- Flup on 23/21	Ly c congress	de juinda
			all redicates



# अखिल भारतीय आयुर्विज्ञान संस्थान, नई दिल्ली-110029

ALL INDIA INSTITUTE OF MEDICAL SCIENCES, NEW DELHI -110029

### आपातकालीन विभाग



UHID No:106973392

(REVISIT)

### (DEPT. OF EMERGENCY MEDICINE)

आपातकालीन नं.(Emergency No): 2024/030/0098631

दिनांक DATE: 11/09/2024

आयु AGE : 2 years 2 months 12 days

समय TIME: 05:09:02 PM

NON-MILC

लिंग/SEX F

नाम NAMI : MISS ISIKA ISIKA

D/O: JAY KISHAN

पता ADDRESS:

मकान संख्या II.NO:

शहर/प्रखंड CTTY/BLOCK:

मोबाइल MOBILE NO:

NAGLA SURAJ, POST-

HIMMATPUR TUNDLA.

FIROZABAD

9634033827

UTTAR PRADESH

गली / मुहल्ला STREET/

MOH:

पिन PIN:

दूरभाष सं. PHONE NO:

96 4033827

स्थान Location:

Paradiatrics Emergency

Criticality: Red / Yellow / Green

द्वारा BROUGHT BY: Relative

Triage: Responsive/

Unresponsive

राज्य STATE:

/min

BP

mmHg RR

/min

spO2

%

Shifted to Paeds/ Main/ New Emergency

sacrococygial tum"- post pers + Excuse

Presenting Complaints

() laude Sp) received stos | cisplatin 10/1/24

Primary Assessment (ABCDE): Assessment Pentagon

c/o non passage of stool 43 days.

Airway

Open & stable (Yes/No If No.....

Breathing: RR 32.../min

Efforts: Normal/Poor/increased

Auscultation:

Air entry:

Normal poor Differential

Added sounds:

(None/Stridor/Wheeze/Crackles

Circulation

HR 120 min

CFT. 28ll

BP.....Hg

Peripheral pulse: Poor/Good

Central pulse:Poor Good

Skin temp: Warm cool

Disability

GCS...17 17

Pupil size...../min

Pupillary Reactions.....

Motor activity:

Normal & Symmetrical/

Asymetrical

Posturing Flacidity/Seizure

Blood Sugar....mg/dl

Exposure:

Colour: Normal/pallor/cyanosis/

mottled

Any other skin lesions.....

Diagnosis

Clow gr. undo

10	क्षेत्र मात्र	F
51	10	2 3
7	4	1
	9	1/2
	P	15/

## डॉ. बी. आर. अम्बेडकर संस्थान रोटरी कैंसर अस्पताल Dr. B.R. Ambedkar Institute Rotary Cancer Hospital अ. ital

OPR-6

-			OI IC
desirement of the second second	DR. B.R.A. IRCH,A	AIIMS,NEW DELHI	DEMICES
1	IRCH No. 304250	Reg.Date-12/09/2024	CIVIISES
-== 1 5 Kr 8B 5	Clinic Paediatric Medical Oncology Cl	inic Clinic No. 2024//7795	
विमान Dept MO	Deptt, MEDICAL ONCOLOGY		Jo
MO MO	General		10
नाम/Name	़ नाम	UHID-106973392	जन्म तिथि/Date of Birth
	Name ISIKA		
	D/O- JAY KISHAN	Sex Age 1/2Y	
1.20	Phone No. 9634033827	Room 6 (Shift Afternoon)	
2 00	Address NAGLA SURAJ, POST-HIMM UTTAR PRADESH, Pin:0, INDIA	MAIPUR TUNDLA, FIRUZABAD,	
030077			
निदान Diagnosis	3		
	MGCT -recurence	Post 1#TIP	
दिनांक/Date		उपचार/Treatment	N. C. S. C.
Doile		O4410 Heatment	
	ympradonilis		
A street			
20 7 14		3	
		5.1	141
1	. five spetus 1 ;	i us 4 sp mount	w man in c
	· peores . /	pason of retire	~ 4x2-(2m
		2000	•
5/14	NA C	· Infanta	
- 4-01	· succived linesolid	to today	
- A. S. C.	· nu		
	Adv		
			he mi
	m . · cland	amycir song	iv 705
2519	. & My - Cools	O	
-			
309			
		nui for Incigion	& Bramage
	. Peds so prin	nun for	V
	1 1 10 000	c plus 4ml T	DC .
	· Sofe. Unigerse	ina.	12024
			2/10/2
		* - 2	ر می ع.
	Muy on 3079/24		05 on 3/10/2024
	1-1-1-1	a second	
		Seeder May	.5
		Serint Soleno	27
		Pedi: 19	
		1 lieus	
		india 2	
		- William	

7838 926 783 डॉ. बी. आर. अम्बेडकर संस्थान रोटरी कैंसर अस्पताल DR. B.R.A. IRCH, AHMS, NEW DELHI अ.भा.आ.सं अस OPR-6 Reg.Date-02/05/2024 बहिरंग रोगी वि IRCH No. 304250 Clinic No. 2023//4311 अस्पताल के अन्दर धूम्रपान मना है /5 Clinic Paed Surgery Clinic Deptt. PAEDIATRIC SURGERY-IRCH Dr Rabushi in Dr Regan IRI General Medon विभाग/Dept. नाम Name ISIKA Sex/Age F/2Y नाम/Name पिता/पुत्र/1 Room 6 (Shift Afternoon) D/O-JAY KISHAN F/S/V Phone No. 9634033827 Address NAGLA SURAJ, POST-HIMMATPUR TUNDLA, FIROZABAD, UTTAR PRADESH, Pin.0, INDIA 40Cksav tomo Sacpolocy realtoner -> 101+ 1EB + exusion -> PEB निदान/Diagnosis दिनांक/Date Premad: - by too Enerch lang Euluis Fi An'I long zup Dexa lap dupois | 2; man long aupois 7/9/24 -17- W1-3-649 63 mg 100 ml NS | 3hr - Di only 155A - D.39 Ifos famide 470 mg 250 NS 20 - 12 - 15

g nesna 100 5 evp @ 0,2,4hr of the familie - mg / 100ml Ms/ Iv mamitol esmi over 30min loneg | mg soy 0.5 CC | 100 M NS /16 of Post Chemo: . 1) T. emget Ing y T. Campol TL 107 OK 1012 T. Deea 2my 00 ( 10012) Syp Lautilore long 1.0 Hs(2) 5 3 4CSE 640 meg S.c from 16 x 5days 15) [ rhow and 6 840 अंगदान-जीवन का बहुमूल्य उपहार / ORGAN DONATION - A GIFT OF LIFE O.R.B.O.AIIMS, 26588360, 26593444, www.orbo.org Helpline-1060 (24 hrs. service) बाहर से आने वाले रोगियों के लिए धर्मशाला की सुविधा उपलब्ध हैं / Dharamshala facility is available for outstation patients

at the de of handle